

Dr. Ephie Sharlin, DMD

Practice Limited to Endodontics

Dr. Roni Amid

Tel Aviv, Israel

Rehovot Dental Center

Rehovot, Israel

Dr. Sharlin Clinic

Bat Hefer, Israel

Dr. Yuval Wind Clinic

Herzlia, Israel

Hebrew University School of Dental Medicine

Clinical Instructor



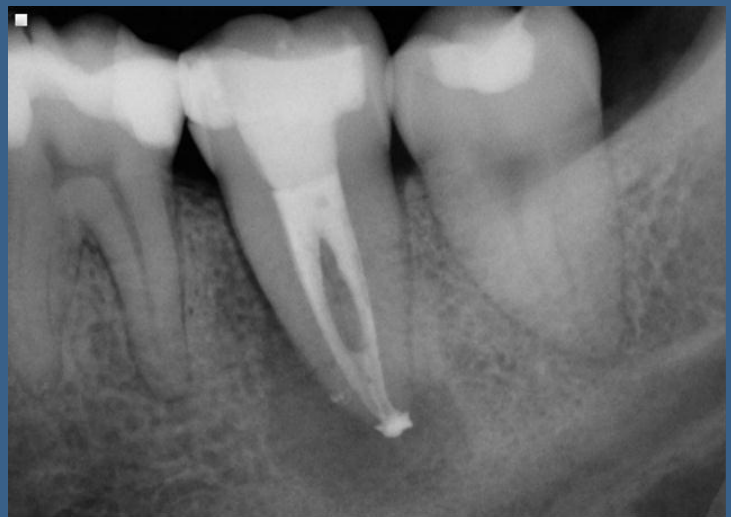

Tooth #37 (3.7 / 18)
Courtesy of Dr. Sharlin



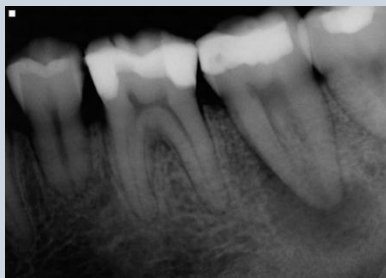

Treatment Information

Date: January, 2011

Patient Status: Healthy, 25 y/o Female

Tooth: 2nd mandibular Molar (37)

Symptoms: None Vital

Comments: 1st session- First Aid, Referred for RCT.

Working Length: 22.5 mm for all canals (Raypax 5, VDW)

Coronal Preparation: **GG 2,3,4**

Canal Shaping: Tooth prepared #10 ISO K-file, PathFile 0.13, #20 ISO K-file, SAF 1.5/25mm

Irrigation: NaOCl 4ml/min with Vatea Pump

Obturation Method: Hybride - Lateral condensation, **AH+** sealer and **Gutta Percha**. Backfilled by vertically condensing warm GP.

Dr. Ephie Sharlin, DMD

Phone: +972-9-878-4020

Fax: +972-77-4080604

drsharlin@bezeqint.net